



johan@starre.se

Anatomi osteologi



johan@starre.se

Columna cervicalis C 1 - C 7

Columna thoracalis T 1 - T 12

Columna lumbalis L 1 - L 5

Columna sacralis = Sacrum S 1 - S 5

Columna coccygialis = Os Coccygis Co 1 - 4 (5)







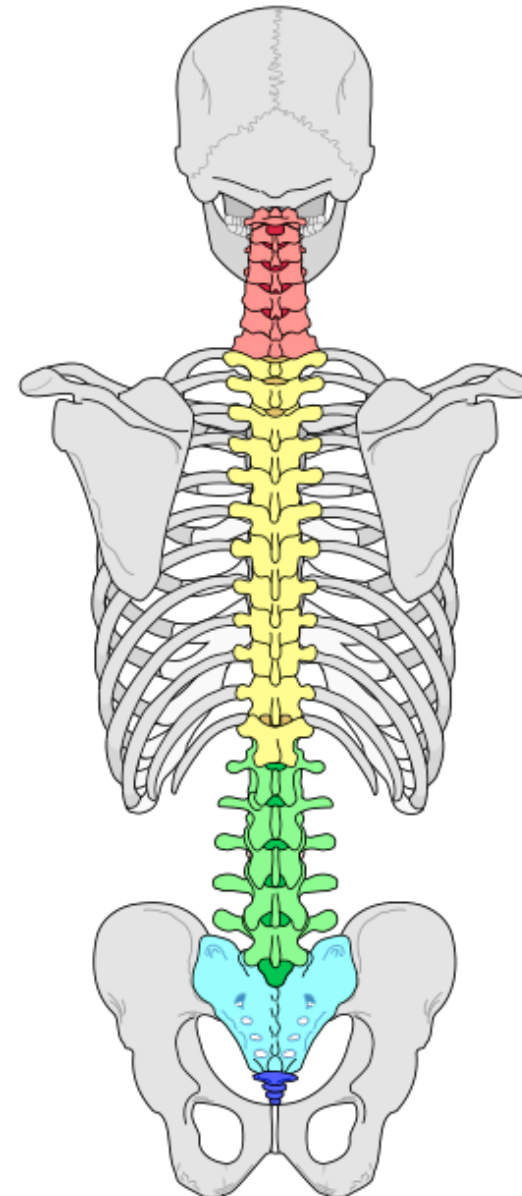

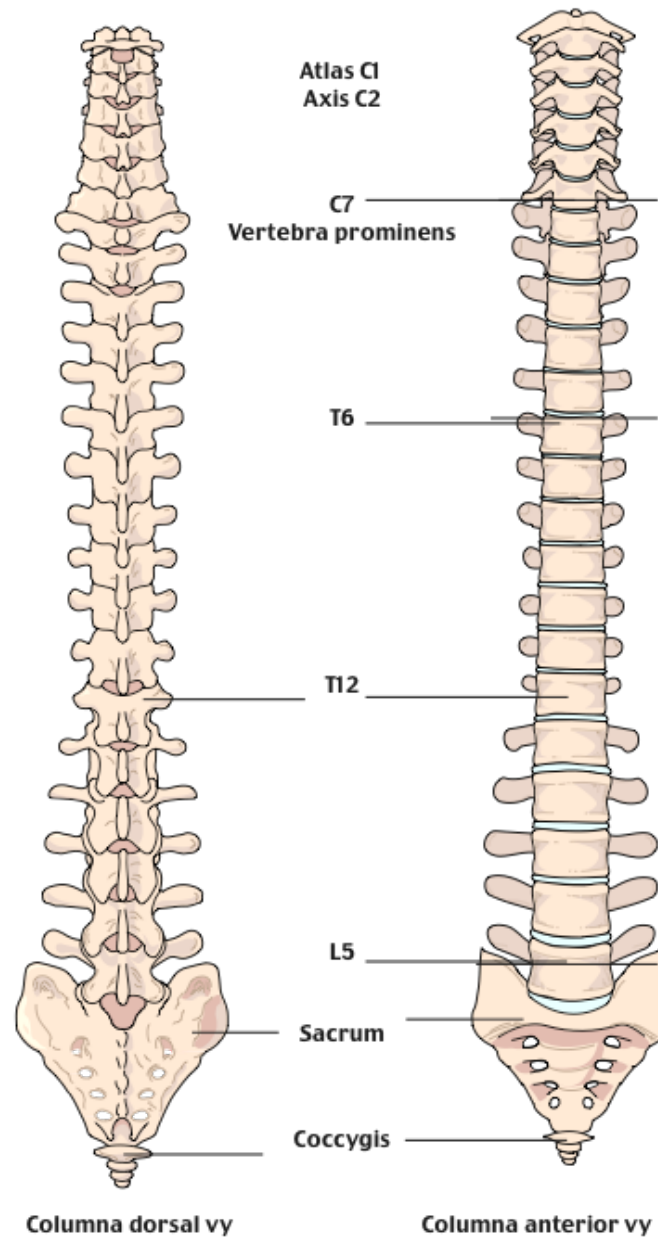

Proc. Articularis superior

Corpus vertebare

Proc. Articularis inferior

Proc. Spinosus

Proc. Transversus

Foramen vertebrale





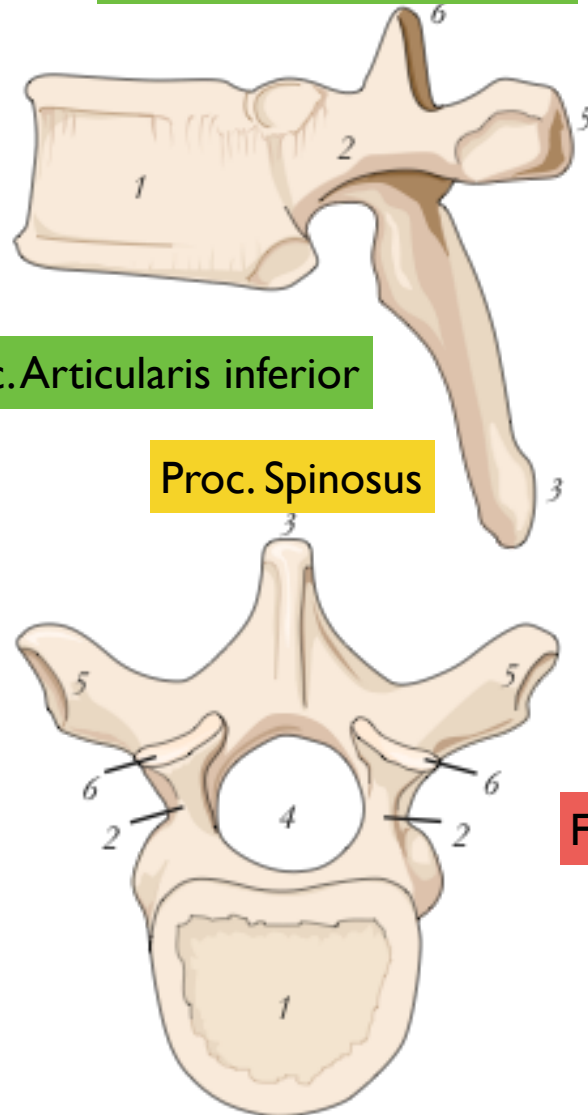

johan@starre.se





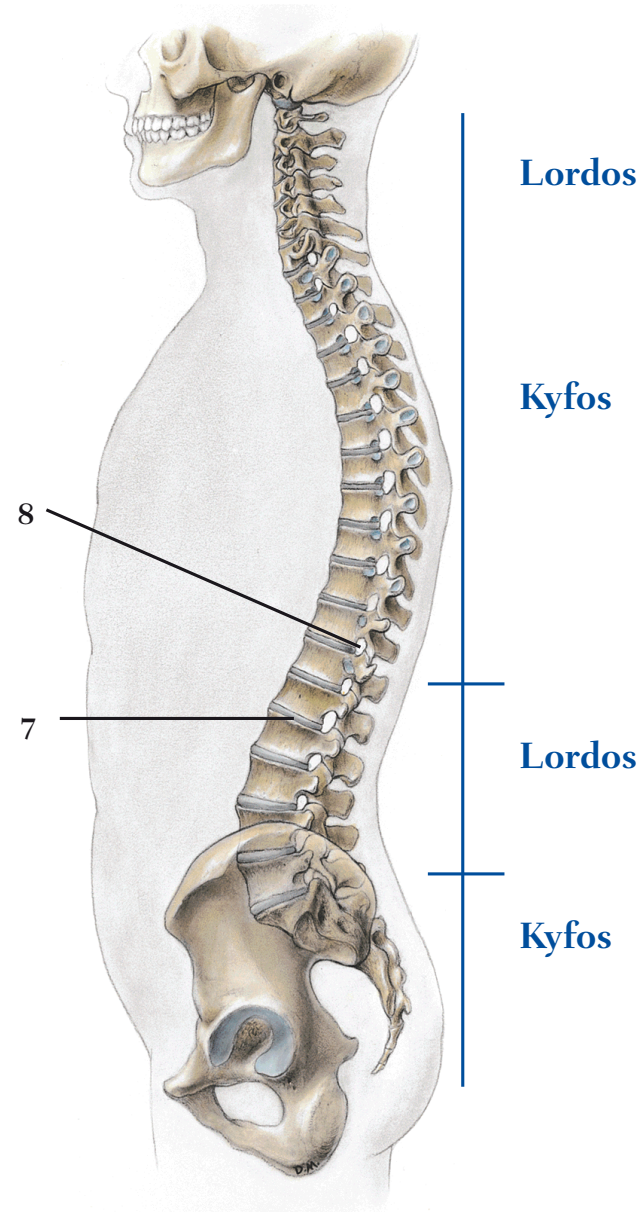

johan@starre.se

Skolios





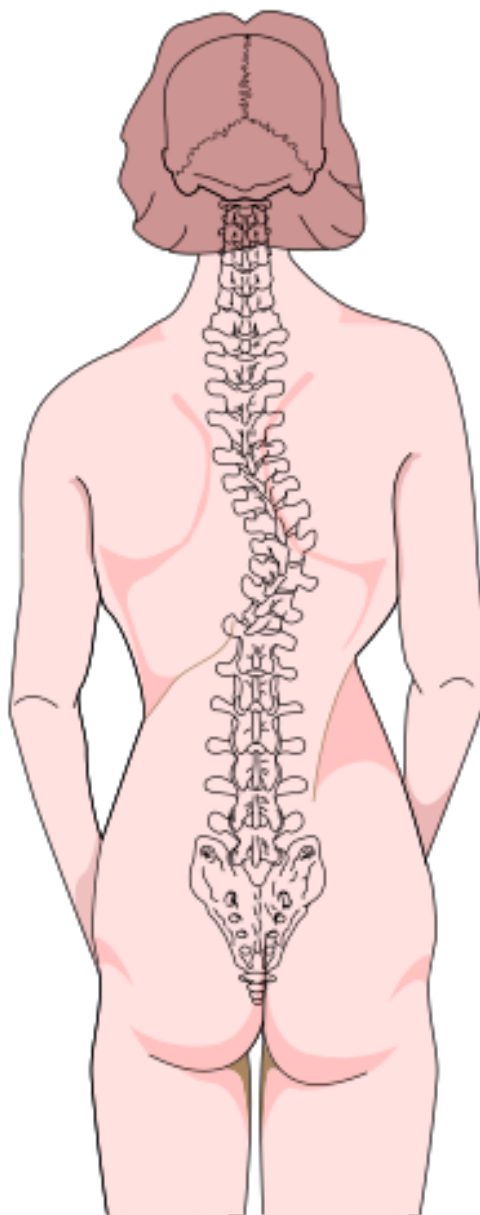

Sternum - bröstben

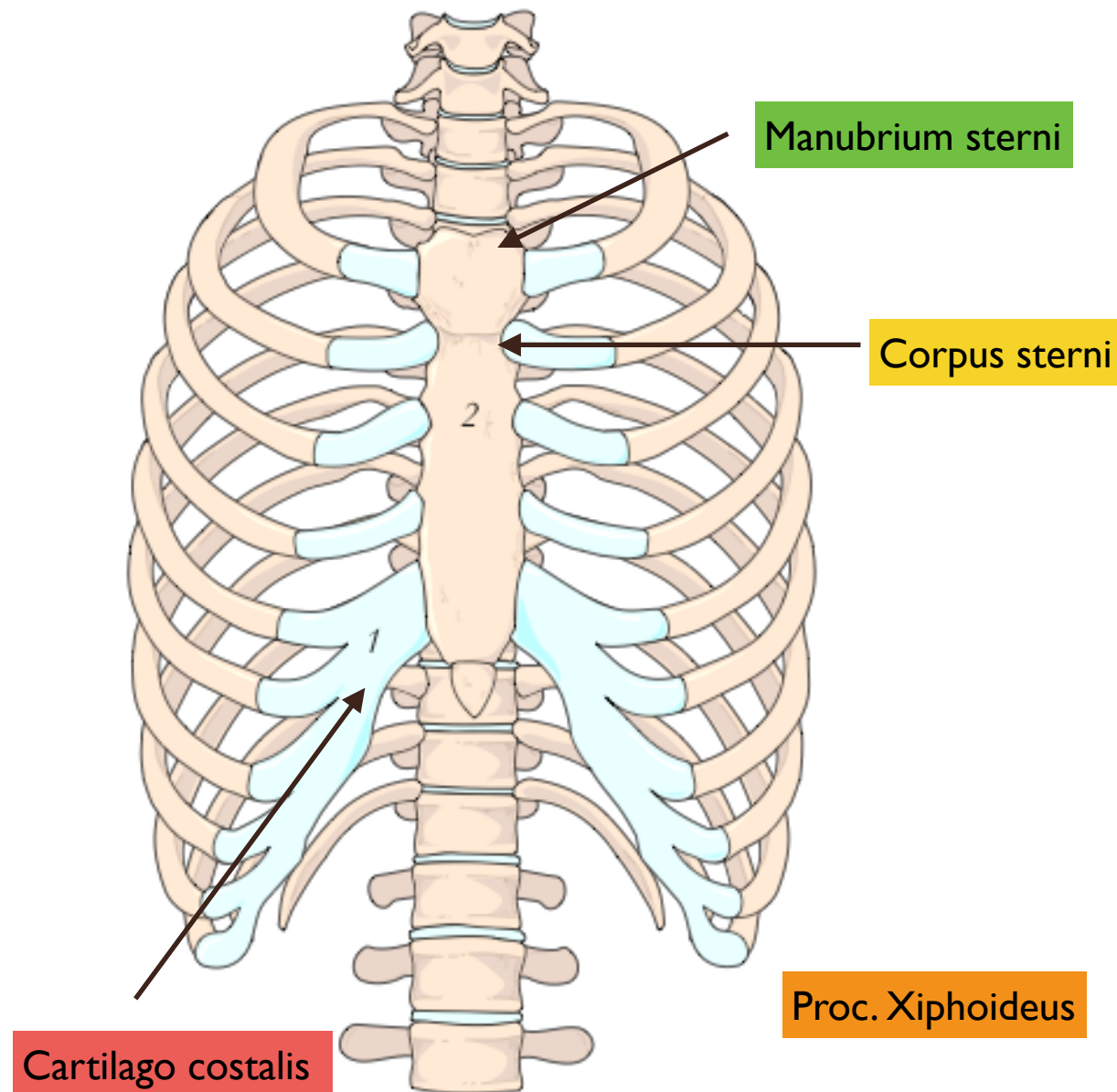

johan@starre.se

Cranium -skallben







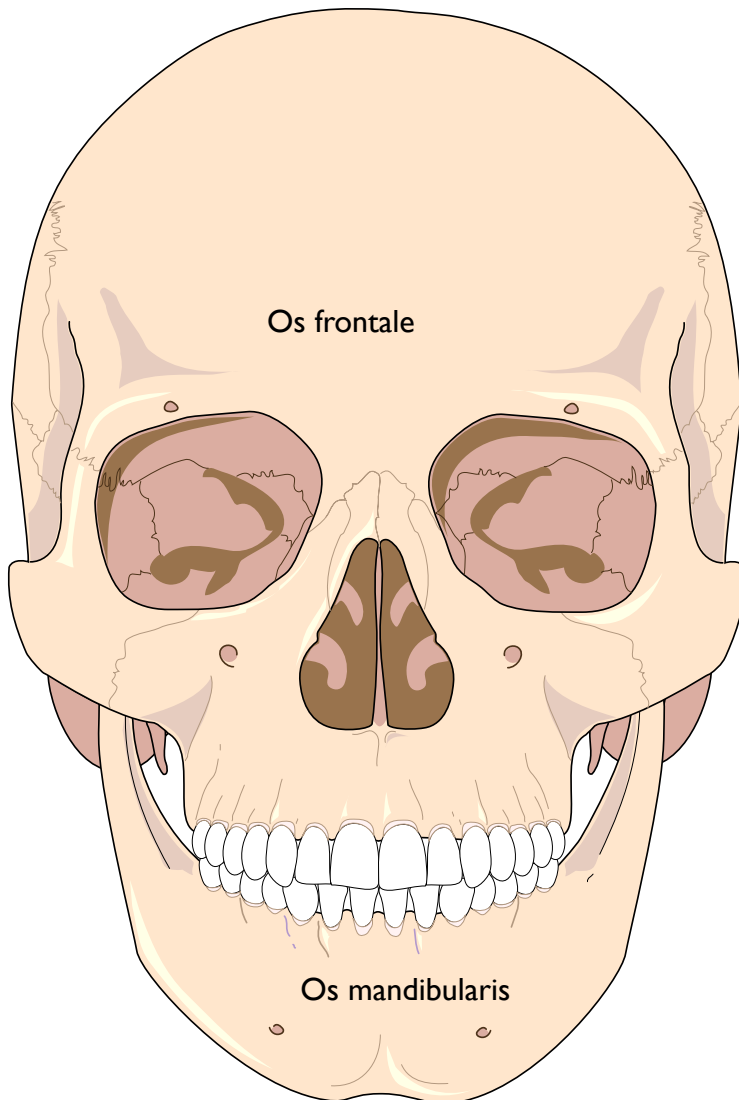

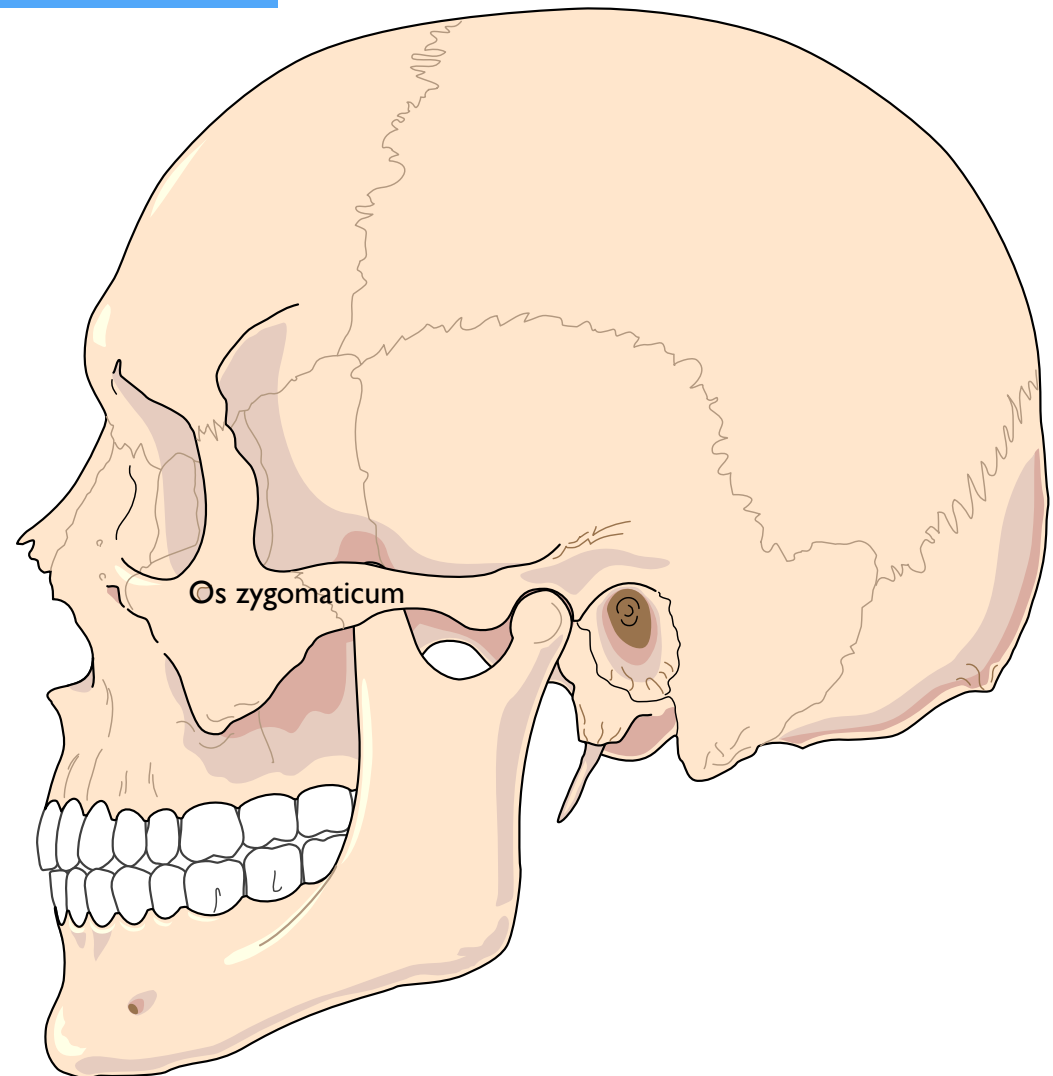

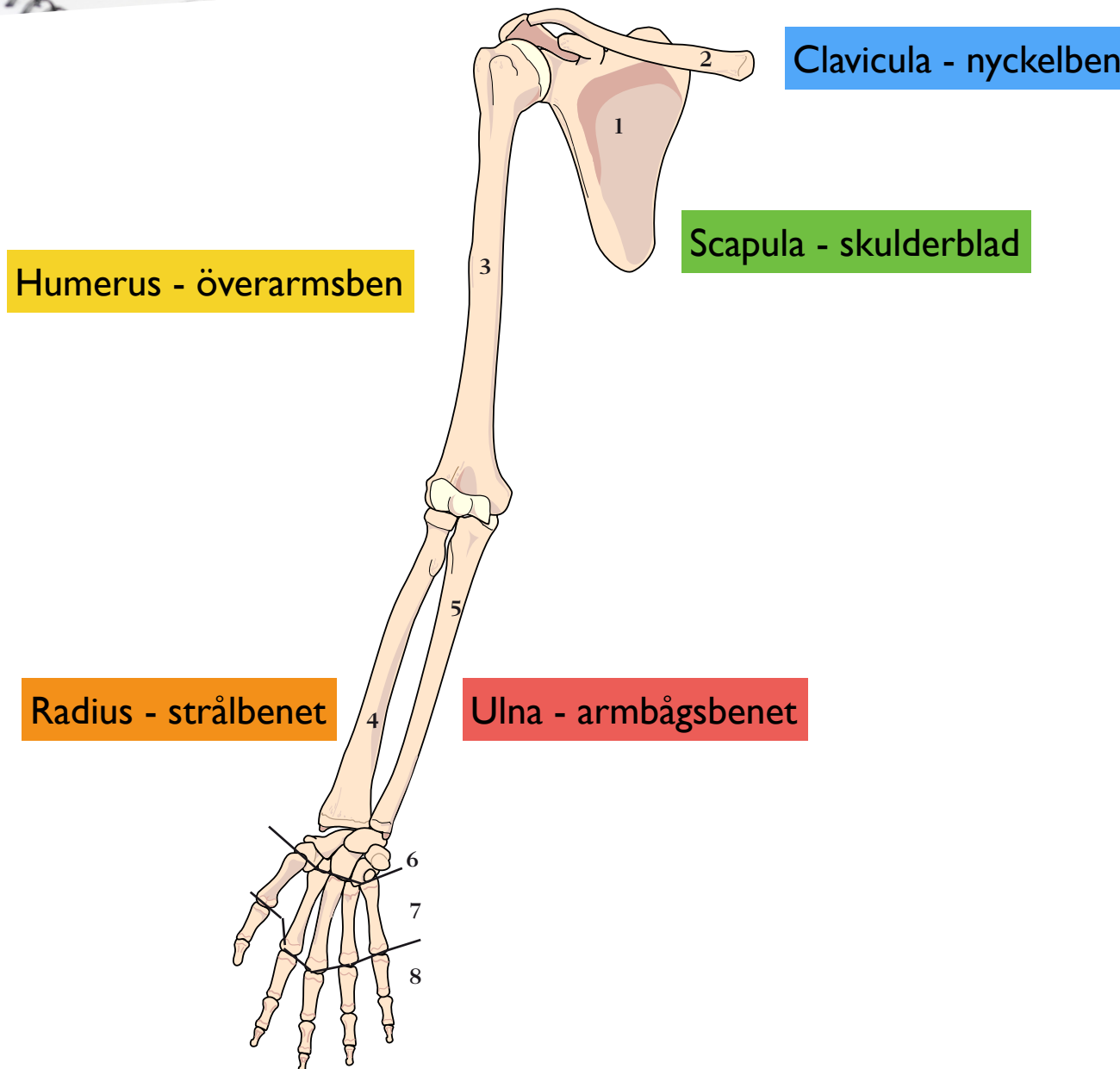

johan@starre.se

Pelvis - bäcken

Femur - lårben

Patella - knäskål

Tibia - skenben

Fibula - vadben





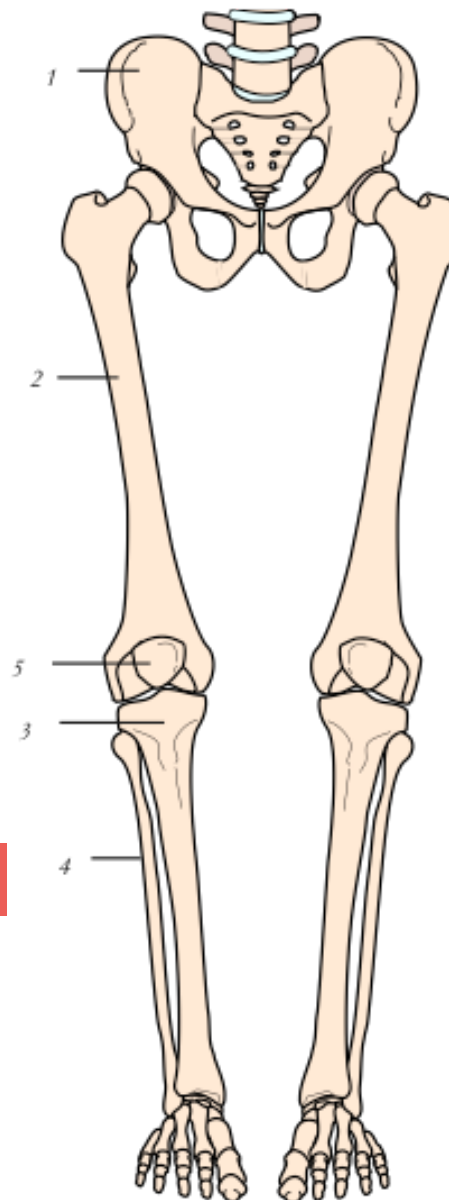

johan@starre.se

Pes - fot

